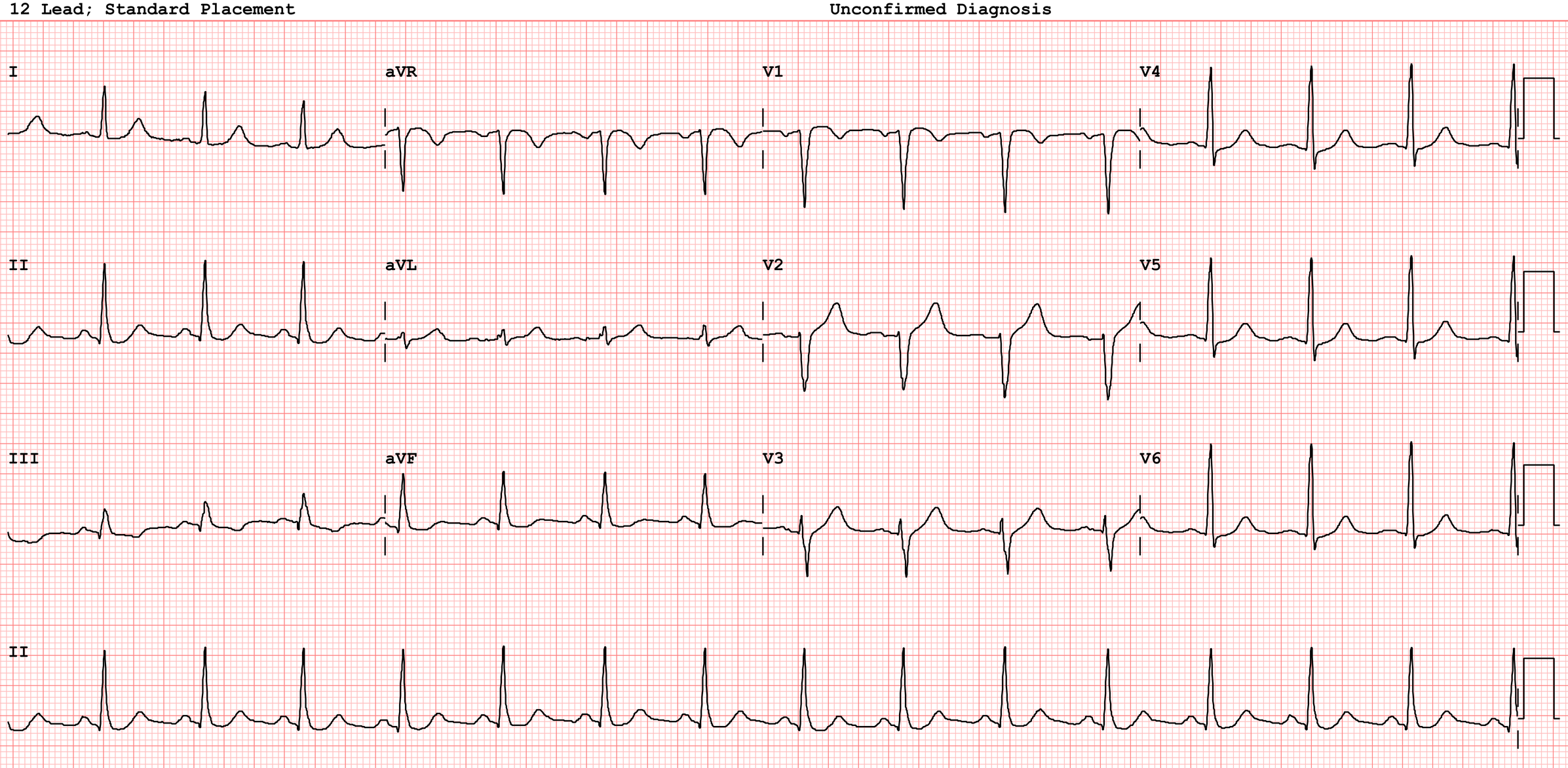
AVULA CHALAM 06/05/2021 12:50:20

65 Years Male SRINIVASA HEART CENTRE,HNK,WGL.

Rate	90	. SINUS RHYTHM	normal P axis, V-rate 50- 99
RR	667	. LEFT ATRIAL ENLARGEMENT	P, P'>60mS, <-0.15mV V1
PR	156	. MINIMAL ST DEPRESSION, INFERIOR LEADS	ST <-0.04mV, II III aVF
QRSD	94		
QT	371		
QTcB	454		
QTcF	425		
--AXIS--			
P	77		
QRS	57		
T	8		

- ABNORMAL ECG -

12 Lead; Standard Placement Unconfirmed Diagnosis



Device: Speed: 25 mm/sec Limb: 10 mm/mV Chest: 10.0 mm/mV F 60~ 0.15-150 Hz 100B CL P?